

STAGE III XANTHOGRANULOMATOUS PYELONEPHRITIS TREATED WITH ANTIBIOTHERAPY AND PERCUTANEOUS DRAINAGE

T. Ergun¹, A. Akin², H. Lakadamyali¹

Xanthogranulomatous pyelonephritis (XPN) is a rare inflammatory condition usually secondary to chronic obstruction caused by nephrolithiasis and resulting in infection and irreversible destruction of the renal parenchyma. Its standard therapy consists of total or partial nephrectomy. A case of stage III xanthogranulomatous pyelonephritis treated with antibiotherapy and percutaneous drainage is presented in this paper.

Key-word: Nephritis.

Xanthogranulomatous pyelonephritis (XPN) is a rare variant of chronic pyelonephritis that is frequently associated with urinary tract obstruction usually caused by nephrolithiasis. Affected cases demonstrate massive renal parenchymal destruction with granulomatous tissue infiltrates containing the lipid-laden macrophages replacing the parenchyma. It is believed that removal of the xanthogranulomatous inflammatory tissue is required for curative therapy. That is why total or partial nephrectomy is recommended for a long-standing mainstay treatment. However, focal XGP cases cured with antibiotherapy alone have also been reported (1-5).

This paper presents a stage III xanthogranulomatous pyelonephritis case cured by antibiotherapy and percutaneous drainage.

Case presentation

A 76-year-old male patient presented to our hospital with the complaint of a right lumbar pain and swelling. His medical history was significant with regard to hypertension and a previous cerebrovascular disease. Physical examination revealed a fluctuating right lumbar mass tender to palpation. The patient's fever was 36.7 C°, and his urinalysis was normal. The white blood cell count was 14300. Ultrasonography (US) evaluation revealed a giant hyperechoic mass in the right kidney lodge, with a centrally located region of increased echogenicity, consistent with acoustic shadowing characteristic for renal

calculi. In addition, a loculated collection containing dense echoes was noticed in the right lumbar region, starting from the subcutaneous area and extending into the right perirenal space. The obtained computed tomography (CT) images demonstrated significant fatty proliferation of the right renal sinus, hilus and perirenal space, focal areas of low density and advanced parenchymal atrophy. The renal contours were preserved. There were central areas of high density and a staghorn calculus. In addition, an anterior displacement of the right colon was noticed due to the space occupying effect of the mass. Besides, a wide collection was observed showing peripheral contrast attenuation and extending from the superior lumbar triangle posteriorly to the subcutaneous tissue, consistent with a perirenal abscess (Fig. 1). The patient was diagnosed with stage III xanthogranulomatous pyelonephritis based on epidemiological properties (advanced age), clinical findings (non-specific and poor symptoms), and CT findings (diffuse atrophic kidney, staghorn stone, low-attenuation parenchymal areas, and widespread perinephritic abscess). In addition, the process was thought to be accompanied by renal replacement lipomatosis, due to observation of significant renal fat proliferation. Antibiotic therapy was initiated (cephasolin and gentamycine), and 2 weeks later a 12F pig-tail catheter was inserted into the abscess cavity under ultrasound guidance. The treatment was continued with cephasolin only following the culture results which indicated

Staphylococcus aureus growth. Following the drainage procedure, irrigation with saline was done twice daily. The catheter was removed on day 25. No collection was noticed with US in the follow-up visits 2 and 4 months later. The low-density renal parenchymal areas were noticed to have disappeared on the follow-up CT obtained a year later, and no recurrent infection was observed.

Discussion

XGP is a chronic renal inflammatory disease that arises from an abnormal host response to bacterial infection and results in parenchymal destruction and replacement with lipid-laden macrophages. The most frequently encountered infecting agents (59-95%) are *E. Coli* and *Proteus mirabilis*. Gram-positive cocci (especially *Staphylococcus aureus*), *Klebsiella* species and *Pseudomonas* species have also been isolated from urinalyses (6).

The main predisposing factors for XGP development are obstruction and genito-urinary system infections. Stone-related obstructions comprise 38-83% of the XGP cases. In addition, diabetes mellitus, lipid metabolism abnormalities, lymphatic obstruction, deterioration of the immune system, leukocyte function abnormalities, malignancy, renal vein occlusion, long-standing paralysis, alcohol, malnutrition, hyperparathyroidy, and renal transplantation are factors that have been described to be weakly correlated with XGP (6-8).

XGP usually affects adults age 50 and above. However, the condition has been described in all age groups. The age range of reported cases is 21 days to 90 years (1, 9, 10). Male children and female adults are more frequently affected by the disease. The disease is typically unilateral, and may be focal, segmental or diffuse. Rarely, however, it can show bilateral involvement (11). Clinical

From: 1. Department of Radiology, Alanya Teaching and Medical Research Center, Baskent University School Medicine, Alanya, Turkey, 2. Department of Radiology, Konya Research and Training Hospital, Konya, Turkey.

Address for correspondence: Dr T. Ergun, M.D., Baskent University School of Medicine, Department of Radiology, Alanya Teaching and Medical Research Center, 07400 Alanya, Antalya, Turkey. E-mail: tarkanergun@yahoo.com

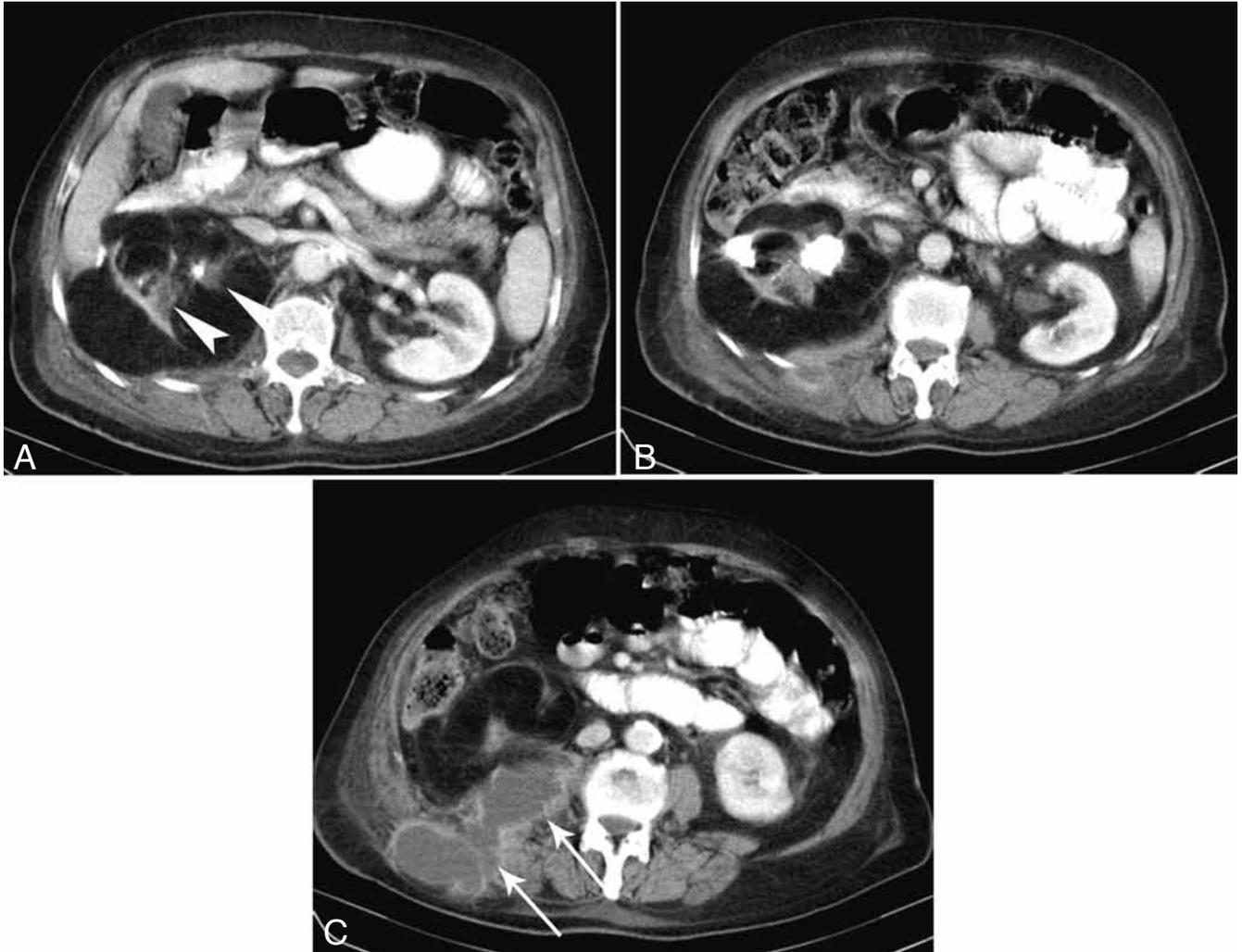

Fig. 1. — Axial CT image showing significant fatty proliferation of the right renal sinus, hilus, and perirenal space, focal low-density areas (arrowheads) and advanced parenchymal atrophy (A). Central areas of high-density and renal calculi are observable (B). In addition, a broad collection is noticed extending from the right lumbar subcutaneous area into the right perirenal space, demonstrating peripheral contrast attenuation, consistent with abscess (arrows) (C).

findings are usually non-specific and include fever, deteriorated general condition, weight loss, insidious low-back pain, and palpable mass. Laboratory findings usually show leukocytosis. Additionally, elevation of C-reactive protein, erythrocyte sedimentation rate and liver enzymes may be observed.

Abdominal CT has been prompted as a good non-invasive diagnostic tool (12). Renal enlargement, calyx dilation, significant cortical thinning, renal stone, and multiple non-homogeneous areas of low-attenuation indicative of abscess and dilated calices are observed in diffuse XGP. In addition, extrarenal XGP extension (to the perirenal space, anterior and posterior pararenal spaces, ipsilateral psoas muscle, the diaphragm, posterior abdominal wall, skin and

bowel wall) and fistula formation are also clearly demonstrated by CT imaging. On the other hand, focal XGP is observed in CT images as a low-density area with no contrast attenuation following intravenous contrast administration. The focal disease can be easily misdiagnosed as a renal tumor. In addition, XGP is sometimes difficult to be differentiated from hydronephrosis or pyonephrosis, malakoplakia, renal abscess or lymphoma.

The basic therapy-determining factor is the stage of the disease. In stage I (20-64%), nephritic XGP, the inflammation is confined to the kidney. In stage II (14-70%), perinephritic XGP, there is involvement of both the kidney and the perirenal area. In stage III (10-36%), as was the case with our patient, involvement of kid-

ney, perirenal area, and diffuse retroperitoneal area is observed (13). Nephrectomy is considered the curative therapy. Total nephrectomy is the most appropriate therapeutic modality for all stages of diffuse XGP, and for stage III focal XGP. On the other hand, segmental resection of the affected kidney may be applied for stage I and II focal XGP cases. However, the present case, and review of the medical literature, are in support of the option of percutaneous drainage and antibiotic treatment for XGP cases.

References

1. Hughes P.M., Gupta S.C., Thomas N.B.: Xanthogranulomatous pyelonephritis in childhood. *Clin Radiol*, 1990, 41: 360-362.

2. Rasoulpour M., Banco L., Mackay I.M., Hight D.W., Berman M.M.: Treatment of focal xanthogranulomatous pyelonephritis with antibiotics. *J Pediatr*, 1984, 105: 423-425.
3. Ramboer K., Oyen R., Verellen S., Vermeersch S., Baert A.L., Verberckmoes R.: Focal xanthogranulomatous pyelonephritis mimicking a renal tumor: CT and MR findings and evolution under therapy. *Nephrol Dial Transplant*, 1997, 12: 1028-1030.
4. Brown P.S. Jr., Dodson M., Weinrub P.S.: Xanthogranulomatous pyelonephritis: report of nonsurgical management of a case and review of the literature. *Clin Infect Dis*, 1996, 22: 308-314.
5. Ho C.I., Wen Y.K., Chen M.L.: Xanthogranulomatous Pyelonephritis Successfully Treated with Antibiotics Only. *J Chin Med Assoc*, 2008, 71: 643-645.
6. Levy M., Baumal R., Eddy A.A.: Xanthogranulomatous pyelonephritis in children. Etiology, pathogenesis, clinical and radiologic features, and management. *Clin Pediatr (Phila)*, 1994, 33: 360-366.
7. Malek R.S., Elder J.S.: Xanthogranulomatous pyelonephritis: a critical analysis of 26 cases and of the literature. *J Urol*, 1978, 119: 589-593.
8. Chuang C.K., Lai M.K., Chang P.L., Huang M.H., Chu S.H., Wu C.J., Wu H.R.: Xanthogranulomatous pyelonephritis: experience in 36 cases. *J Urol*, 1992, 147: 333-336.
9. Hammadeh M.Y., Nicholls G., Calder C.J., Buick R.G., Gornall P., Corkery J.J.: Xanthogranulomatous pyelonephritis in childhood: pre-operative diagnosis is possible. *Br J Urol*, 1994, 73: 83-86.
10. Youngson G.G., Gray E.S.: Neonatal xanthogranulomatous pyelonephritis. *Br J Urol*, 1990, 65: 541-542.
11. Ozcan H., Akyar S., Atasoy C.: An unusual manifestation of xanthogranulomatous pyelonephritis: bilateral focal solid renal masses. *AJR*, 1995, 165: 1552-1553.
12. Goldman S.M., Hartman D.S., Fishman E.K., Finizio J.P., Gatewood O.M., Siegelman S.S. CT of Xanthogranulomatous Pyelonephritis: Radiologic-Pathologic Correlation. *AJR*, 1984 May, 142: 963-969.
13. Dunnick N.R., Sandler C.M., Amis E.S., Newhouse J.H. Renal inflammatory disease. In: Dunnick N.R., Sandler C.M., Amis E.S., Newhouse J.H., eds. *Textbook of urology*. 2nd ed. Baltimore: Williams & Wilkins, 1997, pp 163-189.



Our selection of new radiology titles!

Problem solving in neuroradiology (Som & Naidich)
Saunders – 656 pp – August 2011 €123.90

Netter's Introduction to Imaging (Cochard)
Saunders – 296 pp – July 2011 €46.50

Nuclear Medicine Radcases (Appelbaum)
Thieme – 232 pp – July 2011 €44.95

Atlas of ultrasound in obstetrics and gynecology 2/e
Doubilet P.M. – Lippincott – July 2011 €199.00

Pediatric Neuroimaging 5/e (Barkovich A.J.)
Lippincott – ca 900 pp – August 2011 €239.90

Pearls & pitfalls in thoracic imaging (Hartman T.)
Cambridge UP – ca 275 pp – August 2011 €79.90

MRI in Practice 4/e (Westbrook C.)
Wiley-Blackwell – ca 456 pp – Sept. 2011 €44.55

ACCO Leuven M-Theresiastraat 2 3000 Leuven Tel 016/29.11.00 Fax 016/20.73.89	ACCO Adréline 43, Rue Martin V 1200 Bruxelles Tel 02/763.16.86 Fax 02/772.10.04	ACCO Gent St-Pietersnieuwstr. 105 9000 Gent Tel 09/235.73.00 Fax 09/235.73.01
------------------------------------------------------------------------------------------	---------------------------------------------------------------------------------------------	-------------------------------------------------------------------------------------------

acco.medical@acco.be
www.accomedical.be